

A Pilot Study to Evaluate 3'-Deoxy-3'-¹⁸F-Fluorothymidine PET for Initial and Early Response Imaging in Mantle Cell Lymphoma

Ken Herrmann*¹, Andreas K. Buck*^{1,2}, Tibor Schuster³, Martina Rudelius⁴, Hans-Jürgen Wester¹, Nicolas Graf⁵, Christine Scheuerer¹, Christian Peschel⁵, Markus Schwaiger¹, Tobias Dechow⁵, and Ulrich Keller⁵

¹Department of Nuclear Medicine, Technische Universität München, Munich, Germany; ²Department of Nuclear Medicine, Universitätsklinikum Würzburg, Würzburg, Germany; ³Institute of Medical Statistics and Epidemiology, Technische Universität München, Munich, Germany; ⁴Institute of Pathology, Technische Universität München, Munich, Germany; and ⁵III. Medical Department, Technische Universität München, Munich, Germany

Mantle cell lymphoma (MCL) is a B-cell non-Hodgkin lymphoma. Proliferation activity is considered an important prognostic marker. Immunohistochemical analysis from core biopsy or lymph node may not represent the proliferation rate. We investigated the in vivo proliferation marker 3'-deoxy-3'-¹⁸F-fluorothymidine (¹⁸F-FLT) to characterize MCL. **Methods:** Eight untreated MCL patients were recruited prospectively. ¹⁸F-FLT PET/CT was performed 45 min after injection of ¹⁸F-FLT. ¹⁸F-FDG PET/CT served as reference. Mean ¹⁸F-FLT standardized uptake values were assessed per lesion and compared with respective ¹⁸F-FDG uptake. Correlation of mean ¹⁸F-FLT and ¹⁸F-FDG uptake in the hottest lesion to Ki67 immunostaining was performed. Five patients underwent repetitive early ¹⁸F-FLT PET. **Results:** All lymphoma lesions identified by ¹⁸F-FDG PET/CT showed increased ¹⁸F-FLT uptake. Semiquantitative analysis revealed a high mean ¹⁸F-FLT standardized uptake value of 9.9 (range, 5.5–15.9). Mean ¹⁸F-FLT uptake and Ki67 expressions showed a strong positive correlation. **Conclusion:** PET using ¹⁸F-FLT as a biomarker for proliferative activity showed a high sensitivity for MCL. ¹⁸F-FLT uptake shows a correlation with proliferation. Our results warrant further analysis of ¹⁸F-FLT PET in MCL.

Key Words: positron emission tomography; mantle cell lymphoma; ¹⁸F-FLT; ¹⁸F-FDG

J Nucl Med 2011; 52:1898–1902

DOI: 10.2967/jnumed.111.094698

Mantle cell lymphoma (MCL) is a subtype of B-cell non-Hodgkin lymphoma characterized by the translocation t(11;14)(q13;q32) resulting in nuclear overexpression of

cyclin D1 in most patients. In addition to the constitutive expression of the cell cycle regulatory protein cyclin D1, various aberrations in apoptotic and DNA damage response pathways have been reported. At initial diagnosis, most patients present with an advanced disease stage (Ann Arbor stage III or IV). Despite major advances in the clinical management of MCL, including treatment with monoclonal anti-CD20-specific antibodies (rituximab), high-dose cytarabin, and consolidation myeloablative therapy followed by hematopoietic stem cell support, MCL is still considered a noncurable disease (1–4).

¹⁸F-FDG PET is a noninvasive imaging technique that is suggested for posttreatment imaging and has been proven useful for routine staging or interim assessment of diffuse large B-cell lymphoma and Hodgkin lymphoma (5–8). In MCL, the sensitivity of ¹⁸F-FDG PET is close to 100%, but ¹⁸F-FDG PET has not yet proven to be beneficial for either response assessment or posttreatment surveillance (9–11). Introduction of the thymidine analog 3'-deoxy-3'-¹⁸F-fluorothymidine (¹⁸F-FLT), a PET tracer derived from the cytostatic drug azidovudine, allows in vivo imaging of proliferating tissues and malignant tumors (12). Here, we present a pilot study that evaluates initial and early interim ¹⁸F-FLT PET and provide evidence for the suitability of ¹⁸F-FLT as an imaging biomarker for noninvasive characterization of MCL.

MATERIALS AND METHODS

Patients and Clinical Data

This study was approved by the ethics committee of the Medical Faculty of Technische Universität München. Eight patients met the inclusion criteria (first diagnosis of MCL, indication for systemic treatment, age ≥ 18 y, and full contractual capability) and were included after signing the informed consent form. According to the initial staging, 1 patient presented with stage II disease and 7 patients with stage IV disease, as indicated by the reference methods (clinical evaluation, bone marrow biopsy, and CT scan). The MCL international prognostic index (MIPI) score was calculated as described earlier (13). Patient characteristics are shown in Table 1.

Received Jun. 20, 2011; revision accepted Aug. 30, 2011.

For correspondence or reprints contact: Ulrich Keller, III. Medical Department, Technische Universität München, Ismaninger Strasse 15, 81675 Munich, Germany.

E-mail: ulrich.keller@lrz.tum.de

*Contributed equally to this work.

Published online Nov. 7, 2011.

COPYRIGHT © 2011 by the Society of Nuclear Medicine, Inc.

TABLE 1
Patient Characteristics (*n* = 8)

| Patient no. | Age (y) | Sex | Stage (Ann Arbor) | Histology (14) | Treatment | Ki67 (%) | MIPI score | MIPI-Ki67score | SUVmax | | | SUVmax ¹⁸ F-FLT | | |
|-------------|---------|--------|-------------------|----------------|-----------|----------|--------------------|--------------------|---------------------|---------------------|------|----------------------------|-----------|-----------|
| | | | | | | | | | ¹⁸ F-FDG | ¹⁸ F-FLT | NA | Mean ± SD | Range | Range |
| 1 | 87 | Male | IVAE | Classic | R | 35 | 6.6 (high) | 7.3 (high) | NA | NA | NA | NA | NA | NA |
| 2 | 71 | Male | IVAE | Classic | R-Benda | 10 | 6.1 (intermediate) | 6.3 (intermediate) | 4.0 | 6.2 | 6.2 | 3.9 ± 2.1 | 2.0–6.2 | 2.0–6.2 |
| 3 | 80 | Female | IIA | Classic | R-Benda | 5 | 7.1 (high) | 7.2 (high) | 10.7 | 8.6 | 8.6 | 8.2 ± 0.7 | 7.7–8.6 | 7.7–8.6 |
| 4 | 65 | Male | IVBE | Classic | MCL-2 | 10 | 6.0 (intermediate) | 6.2 (intermediate) | 5.6 | 7.7 | 7.7 | 5.8 ± 1.2 | 4.5–7.7 | 4.5–7.7 |
| 5 | 75 | Female | IVB | Blastoid | R-Benda | 85 | 6.2 (intermediate) | 8.0 (high) | 11.7 | 19.6 | 19.6 | 17.6 ± 2.6 | 14.5–19.6 | 14.5–19.6 |
| 6 | 74 | Female | IVBE | Classic | R-CHOP | 40 | 7.1 (high) | 7.9 (high) | 9.6 | 15.1 | 15.1 | 11.4 ± 2.2 | 9.3–15.1 | 9.3–15.1 |
| 7 | 47 | Male | IVA | Blastoid | MCL-2 | 80 | 5.4 (low) | 7.1 (high) | 11.5 | 14.5 | 14.5 | 12.2 ± 2.9 | 8.2–14.5 | 8.2–14.5 |
| 8 | 67 | Male | IVA | Classic | R-CHOP | 1 | 6.3 (intermediate) | 6.4 (intermediate) | 8.5 | 9.5 | 9.5 | 7.6 ± 1.3 | 6.3–9.5 | 6.3–9.5 |

R = rituximab; NA = not applicable in patient with no uptake; R-Benda = rituximab, bendamustine; R-CHOP = rituximab, cyclophosphamide, doxorubicin, vincristine, prednisolone; MCL-2 (analog) = rituximab-maxiCHOP, alternating with rituximab high-dose cytarabine (3).

Histology and Immunohistochemistry

Lymphomas were classified according to the updated World Health Organization classification system (14). Slides of 5- to 6-μm sections cut from formalin-fixed paraffin-embedded tissues were deparaffinized and stained with hematoxylin and eosin (Dako), dehydrated, and then covered with a coverslip. For immunohistochemistry, 2-μm sections were deparaffinized. Antigen retrieval was performed by pressure cooking in citrate buffer (pH 6) for 7 min. All 8 patients were cyclin D1-positive as assessed by immunohistochemistry (clone sp4; DCS Innovative Diagnostik-Systeme). Proliferation was analyzed using the proliferation marker Ki67 (monoclonal antibody clone MIB-1; Dako). Two independent hematopathologists analyzed high-power fields (×40) of each primary MCL.

Imaging and Data Analysis

Baseline ¹⁸F-FLT PET and ¹⁸F-FDG PET/CT examinations were performed within 1 wk before therapy, together with routine staging modalities (clinical examination, CT, bone marrow biopsy). ¹⁸F-FLT PET was repeated in 5 patients at an average of 6.2 d (median, 6.0; range, 5.0–7.0 d) after the start of the first course of immunochemotherapy. ¹⁸F-FLT was synthesized as previously described (15). PET was performed 45 min after injection of approximately 300 MBq of ¹⁸F-FLT (range, 270–340 MBq) as previously described (16). All PET scans were evaluated by 2 observers unaware of the clinical data and the results of other imaging studies. Circular regions of interest (diameter, 1.5 cm) were placed in the area with the highest tumor activity, as previously published (17). Mean standardized uptake values (SUVs) were calculated from each region of interest using the formula SUV = measured activity concentration (Bq/g) × body weight (g)/injected activity (Bq).

Statistical Analysis

Statistical analyses were performed using PASW Statistics software (version 18.0; SPSS, Inc.). Because of the small sample size and the rather explorative nature of the study, no formal tests were conducted. The arithmetic mean, median, and range were reported for description of quantitative data. Correlation coefficients according to Pearson (*r*) or, if appropriate, according to Spearman (*ρ*), were calculated with 95% confidence intervals.

RESULTS

¹⁸F-FLT Uptake Values in MCL and Correlation with ¹⁸F-FDG Uptake Parameters

In 7 of 8 patients ¹⁸F-FLT PET (Fig. 1, representative images) and ¹⁸F-FDG PET scans showed increased uptake, whereas, after removal of a single lymph node, 1 patient showed no residual lymphoma tissue on PET. Initial mean uptake of ¹⁸F-FLT in lymphoma manifestations (mean ¹⁸F-FLT SUV_{mean}) was 9.9 (median, 8.2; range, 5.5–15.9). Corresponding maximum ¹⁸F-FLT uptake values ranged from 6.2 to 19.6, resulting in a mean of maximum SUV (SUV_{max}) of 11.6 (median, 9.5). Corresponding uptake values for the baseline ¹⁸F-FDG PET scan were 7.4 for mean SUV_{mean} (median, 7.6; range, 3.0–10.3) and 8.8 for mean SUV_{max} (median, 9.6; range, 4.0–11.7). Mean SUV_{mean} and mean SUV_{max} were higher for ¹⁸F-FLT than for ¹⁸F-FDG, reaching statistical significance only for SUV_{mean} (*P* = 0.043).

FIGURE 1. (Left) ^{18}F -FLT PET images of patient 7 with blastoid MCL. Representative hematoxylin and eosin staining, cyclin D1, and Ki67 (MIB-1) immunohistochemistry (80% positivity). (Right) ^{18}F -FLT PET images of patient 4 with classic MCL. Representative hematoxylin and eosin staining, cyclin D1, and Ki67 (MIB-1) immunohistochemistry (10% positivity). HE = hematoxylin and eosin.



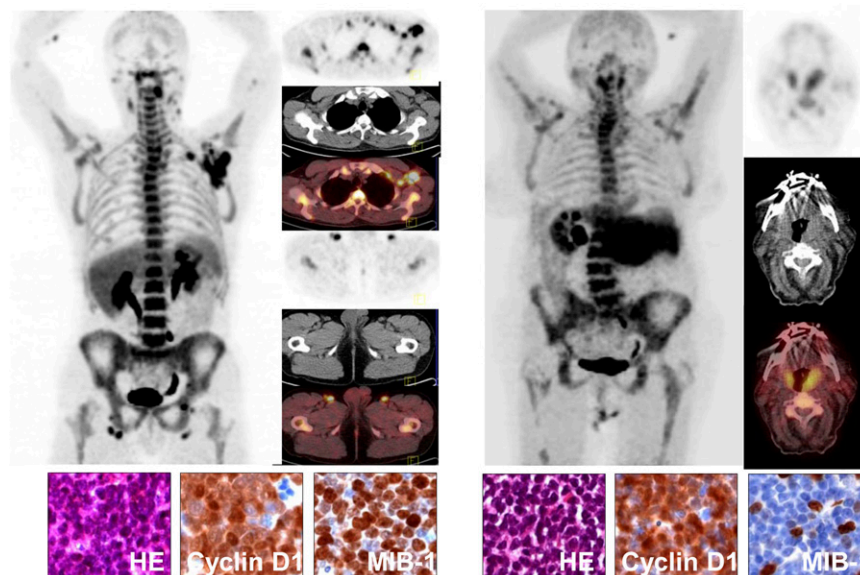

and 0.051, respectively). Correlation of ^{18}F -FLT and ^{18}F -FDG uptake values was revealed to be strongly positive (Spearman ρ , +0.76; 95% confidence interval [CI], +0.01 to +0.96; Fig. 2A). Up to 5 lesions in every patient were measured, revealing a heterogeneous uptake pattern (Table 1). However, inpatient variability of uptake values appeared to be less than the interpatient variability.

Correlation of ^{18}F -FLT Uptake Parameters to Ki67 Expression and MIPI Score

Ki67 immunohistochemistry was performed in all PET-positive patients ($n = 7$). Ki67-positive lymphoma cells ranged between 1% and 85% (mean, 33%; median, 10%). Correlation analysis between initial ^{18}F -FLT uptake and Ki67 proliferation index showed a strong correlation, namely higher Ki67 proliferation in patients with higher initial ^{18}F -FLT uptake values (Pearson r , +0.91; 95% CI, +0.50 to +0.99). The MIPI ranged from 5.4 to 7.1 (mean, 6.4; median, 6.3), and the MIPI including Ki67 (MIPI-Ki67) ranged from 6.2 to 8.0 (mean, 7.1; median, 7.2). Mean initial ^{18}F -FLT uptake values and MIPI-Ki67 showed a strong positive correlation (Pearson r , +0.84; 95% CI, +0.25 to +0.98; Fig. 2B). There was no considerable correlation between ^{18}F -FLT uptake and MIPI (Spearman ρ , +0.14; 95% CI, -0.69 to +0.81).

Early Response Assessment by ^{18}F -FLT Uptake Parameters

Five patients participated in the early response assessment phase of this study. One week after the start of treatment, ^{18}F -FLT uptake showed a mean SUV_{mean} decrease of 45% (range, -15% to 96%). The corresponding mean SUV_{max} decrease was 44% (range, -15% to 94%). We observed a heterogeneous change in ^{18}F -FLT uptake, with an SUV decrease greater than 80% in 2 patients (SUV_{mean} , 84% and 96%; SUV_{max} , 84% and 94%), whereas in 2 patients ^{18}F -FLT uptake decreased by only 20% and 38% for

SUV_{mean} (25% and 35% for SUV_{max} , respectively, Fig. 3), and in 1 patient the uptake even increased (15% each for SUV_{mean} and SUV_{max} , respectively).

Clinical Response Assessment

One patient received rituximab monotherapy. All other patients received combined immunochemotherapy (Table 1). All patients responded to antibody therapy or immunochemotherapy (with 6 patients achieving complete response as assessed by conventional CT staging and 2 patients with a partial response, 1 after cycle 6 and 1 after cycle 3, with therapy ongoing). Because of the low number of patients, no correlation between ^{18}F -FLT or MIPI and response was assessed.

DISCUSSION

All evaluable patients presented with intense uptake of the radionucleoside ^{18}F -FLT, and all of the MCL lesions identified by conventional imaging modalities (spiral CT, ^{18}F -FDG PET/CT) were visible by ^{18}F -FLT PET. The good visibility of aggressive lymphoma by ^{18}F -FLT PET is in agreement with several previously published trials in other subentities (17,18). Several studies have analyzed the ^{18}F -FDG PET avidity of MCL (9,10). These reports indicate that the sensitivity in detecting bone marrow involvement is rather low (9), and our results indicate that this is even more the case for ^{18}F -FLT PET.

A combined clinical and biologic score (MIPI) has recently been established that allows a reliable estimation of the individual clinical course. In addition, cell proliferation assessment (Ki67) is a strong prognostic marker (13). These results confirmed a previous transcriptome analysis that identified a predictive 20-gene proliferation signature (19). Even in this small pilot study, we were able to detect a strong positive correlation between proliferation, as assessed by Ki67 staining or MIPI-Ki67, and ^{18}F -FLT

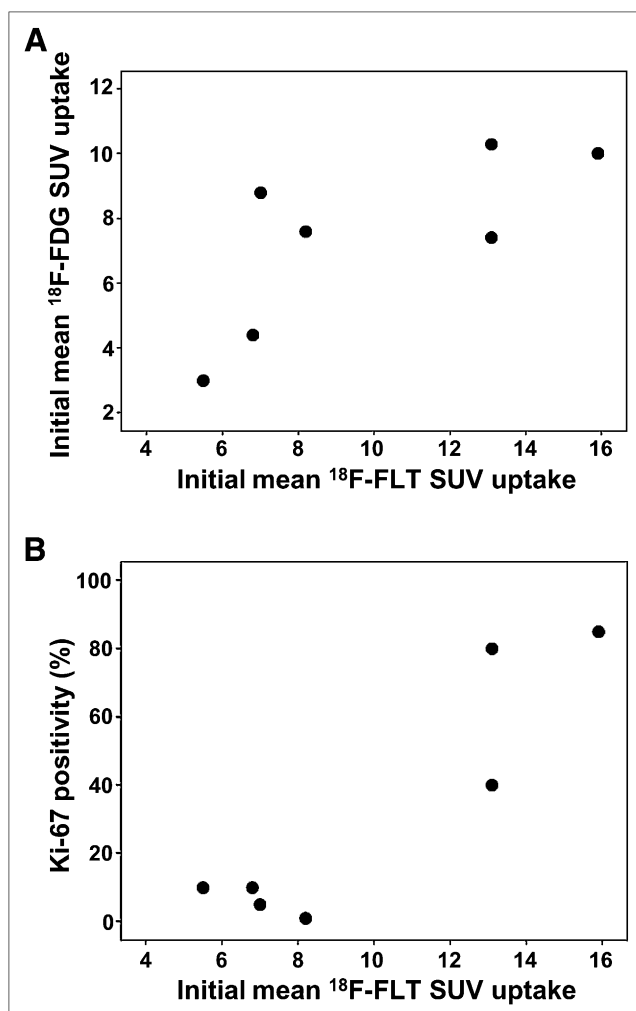

FIGURE 2. Correlation between initial mean ^{18}F -FLT SUV_{mean} and initial mean ^{18}F -FDG- SUV_{mean} uptake (A) and initial mean ^{18}F -FLT SUV_{mean} uptake and Ki67 positivity (%) (B).

uptake. This correlation indicates that ^{18}F -FLT PET is a proper sensitive tool to estimate the proliferative activity of MCL, which has been shown earlier for ^{18}F -FDG PET when comparing blastoid versus classic MCL (9).

Four of 5 patients who entered the early response assessment part of the study showed a substantial decrease in ^{18}F -FLT uptake. Because of the low number of patients and the short follow-up period, descriptive results have been presented regarding individual changes of the ^{18}F -FLT SUV early after start of therapy. Because all patients in this study responded to treatment, we cannot at this point come to a conclusion on the predictive value of ^{18}F -FLT PET for response assessment. Negativity for minimal residual disease (MRD) assessed by polymerase chain reaction after 3–4 cycles of immunochemotherapy has recently been shown to be a highly predictive marker for progression-free survival (20). A positive correlation between early ^{18}F -FLT PET responses and MRD negativity at midterm may allow the establishment of the clinical value of this imaging tech-

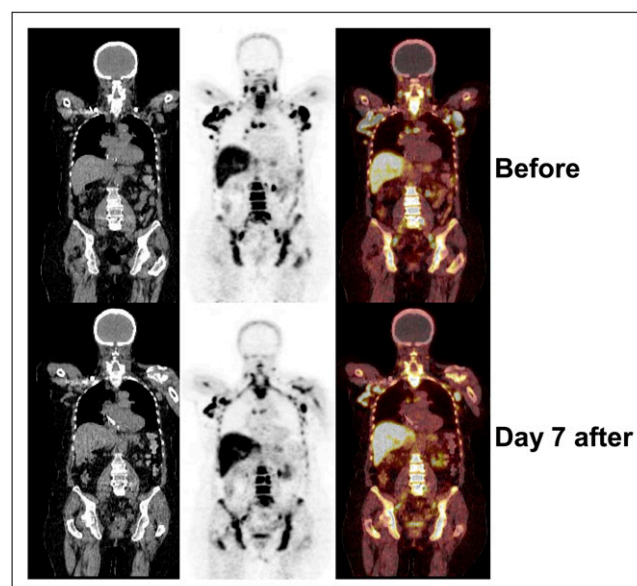

FIGURE 3. Early response assessment by ^{18}F -FLT PET. Shown are images of patient 5 before initiation of immunochemotherapy and at day 7 after initiation of chemotherapy. SUV_{mean} and SUV_{max} decreased by 38% and 35%, respectively.

nique in MCL and may in the long term lead to therapeutic changes based on imaging results.

CONCLUSION

Our data demonstrate that ^{18}F -FLT PET is a promising and sensitive tool for the detection of MCL lesions. Even in our limited-patient-number study, we detected a strong positive correlation (lower 95% confidence limit, modest positive correlation) of ^{18}F -FLT uptake and proliferation assessed by Ki67 staining. Our data justify further evaluation in larger cohorts, especially with regard to response and the predictive MRD levels to integrate initial or interim ^{18}F -FLT PET as a predictive tool in the clinical management of MCL patients.

DISCLOSURE STATEMENT

The costs of publication of this article were defrayed in part by the payment of page charges. Therefore, and solely to indicate this fact, this article is hereby marked “advertisement” in accordance with 18 USC section 1734.

ACKNOWLEDGMENTS

We thank Brigitte Dzewas and Coletta Kruschke for expert technical support. This work was supported by the Collaborative Research Centre SFB 824 Imaging for Selection, Monitoring and Individualization of Cancer Therapies (Deutsche Forschungsgemeinschaft, project C3) and the Transregional Collaborative Research Centre TRR 54 Growth and Survival, Plasticity and Cellular Interactivity in Lymphoid Malignancies (Deutsche Forschungsgemeinschaft,

project C5). No other potential conflict of interest relevant to this article was reported.

REFERENCES

- Williams ME, Connors JM, Dreyling MH, et al. Mantle cell lymphoma: report of the 2010 Mantle Cell Lymphoma Consortium Workshop. *Leuk Lymphoma*. 2011;52:24–33.
- Fernández V, Hartmann E, Ott G, Campo E, Rosenwald A. Pathogenesis of mantle-cell lymphoma: all oncogenic roads lead to dysregulation of cell cycle and DNA damage response pathways. *J Clin Oncol*. 2005;23:6364–6369.
- Geisler CH. Front-line treatment of mantle cell lymphoma. *Haematologica*. 2010;95:1241–1243.
- Herrmann A, Hoster E, Zwingers T, et al. Improvement of overall survival in advanced stage mantle cell lymphoma. *J Clin Oncol*. 2009;27:511–518.
- Cheson BD, Pfistner B, Juweid ME, et al. Revised response criteria for malignant lymphoma. *J Clin Oncol*. 2007;25:579–586.
- Haioun C, Itti E, Rahmouni A, et al. [¹⁸F]fluoro-2-deoxy-D-glucose positron emission tomography (FDG-PET) in aggressive lymphoma: an early prognostic tool for predicting patient outcome. *Blood*. 2005;106:1376–1381.
- Moskowitz CH, Schoder H, Teruya-Feldstein J, et al. Risk-adapted dose-dense immunochemotherapy determined by interim FDG-PET in advanced-stage diffuse large B-cell lymphoma. *J Clin Oncol*. 2010;28:1896–1903.
- Casasnovas RO, Meignan M, Berriolo-Riedinger A, et al. SUVmax reduction improves early prognosis value of interim positron emission tomography scans in diffuse large B-cell lymphoma. *Blood*. 2011;118:37–43.
- Brepeols L, Stroobants S, De Wever W, et al. Positron emission tomography in mantle cell lymphoma. *Leuk Lymphoma*. 2008;49:1693–1701.
- Bodet-Milin C, Touzeau C, Leux C, et al. Prognostic impact of ¹⁸F-fluoro-deoxyglucose positron emission tomography in untreated mantle cell lymphoma: a retrospective study from the GOELAMS group. *Eur J Nucl Med Mol Imaging*. 2010;37:1633–1642.
- Gill S, Wolf M, Prince HM, et al. [¹⁸F]fluorodeoxyglucose positron emission tomography scanning for staging, response assessment, and disease surveillance in patients with mantle cell lymphoma. *Clin Lymphoma Myeloma*. 2008;8:159–165.
- Shields AF, Grierson JR, Dohmen BM, et al. Imaging proliferation in vivo with [¹⁸F]FLT and positron emission tomography. *Nat Med*. 1998;4:1334–1336.
- Hoster E, Dreyling M, Klapper W, et al. A new prognostic index (MIPI) for patients with advanced-stage mantle cell lymphoma. *Blood*. 2008;111:558–565.
- Swerdlow SH, Campo E, Harris NL, et al., eds. *WHO Classification of Tumours of Haematopoietic and Lymphoid Tissues*. 4th ed. Lyon, France: International Agency for Research on Cancer; 2008.
- Machulla HJ, Blocher A, Kuntzsch M, Pierr M, Wei R, Grierson J. Simplified labeling approach for synthesizing 3'-deoxy-3'-[¹⁸F]fluorothymidine ([¹⁸F]FLT). *J Radioanal Nucl Chem*. 2000;243:843–846.
- Herrmann K, Buck AK, Schuster T, et al. Predictive value of initial ¹⁸F-FLT uptake in patients with aggressive non-Hodgkin lymphoma receiving R-CHOP treatment. *J Nucl Med*. 2011;52:690–696.
- Herrmann K, Wieder HA, Buck AK, et al. Early response assessment using 3'-deoxy-3'-[¹⁸F]fluorothymidine-positron emission tomography in high-grade non-Hodgkin's lymphoma. *Clin Cancer Res*. 2007;13:3552–3558.
- Buck AK, Bommer M, Stilgenbauer S, et al. Molecular imaging of proliferation in malignant lymphoma. *Cancer Res*. 2006;66:11055–11061.
- Rosenwald A, Wright G, Wiestner A, et al. The proliferation gene expression signature is a quantitative integrator of oncogenic events that predicts survival in mantle cell lymphoma. *Cancer Cell*. 2003;3:185–197.
- Pott C, Hoster E, Delfau-Larue MH, et al. Molecular remission is an independent predictor of clinical outcome in patients with mantle cell lymphoma after combined immunochemotherapy: a European MCL intergroup study. *Blood*. 2010;115:3215–3223.



The Journal of
NUCLEAR MEDICINE

A Pilot Study to Evaluate 3'-Deoxy-3'-¹⁸F-Fluorothymidine PET for Initial and Early Response Imaging in Mantle Cell Lymphoma

Ken Herrmann, Andreas K. Buck, Tibor Schuster, Martina Rudelius, Hans-Jürgen Wester, Nicolas Graf, Christine Scheuerer, Christian Peschel, Markus Schwaiger, Tobias Dechow and Ulrich Keller

J Nucl Med. 2011;52:1898-1902.

Published online: November 7, 2011.

Doi: 10.2967/jnumed.111.094698

This article and updated information are available at:

<http://jnm.snmjournals.org/content/52/12/1898>

Information about reproducing figures, tables, or other portions of this article can be found online at:

<http://jnm.snmjournals.org/site/misc/permission.xhtml>

Information about subscriptions to JNM can be found at:

<http://jnm.snmjournals.org/site/subscriptions/online.xhtml>

The Journal of Nuclear Medicine is published monthly.
SNMMI | Society of Nuclear Medicine and Molecular Imaging
1850 Samuel Morse Drive, Reston, VA 20190.
(Print ISSN: 0161-5505, Online ISSN: 2159-662X)

© Copyright 2011 SNMMI; all rights reserved.

 SOCIETY OF
NUCLEAR MEDICINE
AND MOLECULAR IMAGING