

Imaging Proliferation in Brain Tumors with ^{18}F -FLT PET: Comparison with ^{18}F -FDG

Wei Chen, MD, PhD¹; Timothy Cloughesy, MD²; Nirav Kamdar, BS¹; Nagichettiar Satyamurthy, PhD¹; Marvin Bergsneider, MD³; Linda Liau, MD, PhD³; Paul Mischel, MD⁴; Johannes Czernin, MD¹; Michael E. Phelps, PhD¹; and Daniel H.S. Silverman, MD, PhD¹

¹Department of Molecular and Medical Pharmacology, David Geffen School of Medicine, UCLA, Los Angeles, California;

²Department of Neurology, David Geffen School of Medicine, UCLA, Los Angeles, California; ³Department of Neurosurgery, David Geffen School of Medicine, UCLA, Los Angeles, California; and ⁴Department of Pathology, David Geffen School of Medicine, UCLA, Los Angeles, California

3'-Deoxy-3'- ^{18}F -fluorothymidine (^{18}F -FLT) is a recently developed PET tracer to image tumor cell proliferation. We characterized ^{18}F -FLT PET of brain gliomas and compared ^{18}F -FLT with ^{18}F -FDG PET in side-by-side studies of the same patients.

Methods: Twenty-five patients with newly diagnosed or previously treated glioma underwent PET with ^{18}F -FLT and ^{18}F -FDG on consecutive days. Three stable patients in long-term remission were included as negative control subjects. Tracer kinetics in normal brain and tumor were measured. Uptake of ^{18}F -FLT and ^{18}F -FDG was quantified by the standardized uptake value (SUV) and the tumor-to-normal tissue (T/N) ratio. The accuracy of ^{18}F -FLT and ^{18}F -FDG PET in evaluating newly diagnosed and recurrent gliomas was compared. More than half of the patients underwent resection after the PET study and correlations between PET uptake and the Ki-67 proliferation index were examined. Patients were monitored for a mean of 15.4 mo (range, 12–20 mo). The predictive power of PET for tumor progression and survival was analyzed using Kaplan–Meier statistics. **Results:** ^{18}F -FLT uptake in tumors was rapid, peaking at 5–10 min after injection and remaining stable up to 75 min. Hence, a 30-min scan beginning at 5 min after injection was sufficient for imaging. ^{18}F -FLT visualized all high-grade (grade III or IV) tumors. Grade II tumor did not show appreciable ^{18}F -FLT uptake and neither did the stable lesions. The absolute uptake of ^{18}F -FLT was low (maximum-pixel SUV [SUV_{max}], 1.33) but image contrast was better than with ^{18}F -FDG (T/N ratio, 3.85 vs. 1.49). ^{18}F -FDG PET studies were negative in 5 patients with recurrent high-grade glioma who subsequently suffered tumor progression within 1–3 mo. ^{18}F -FLT SUV_{max} correlated more strongly with Ki-67 index ($r = 0.84$; $P < 0.0001$) than ^{18}F -FDG SUV_{max} ($r = 0.51$; $P = 0.07$). ^{18}F -FLT uptake also had more significant predictive power with respect to tumor progression and survival ($P = 0.0005$ and $P = 0.001$, respectively). **Conclusion:** Thirty-minute ^{18}F -FLT PET 5 min after injection was more sensitive than ^{18}F -FDG to image recurrent high-grade tumors, correlated better with Ki-67 values, and was a more powerful predictor of tumor progression and survival. Thus, ^{18}F -FLT appears to be a

promising tracer as a surrogate marker of proliferation in high-grade gliomas.

Key Words: ^{18}F -FLT; ^{18}F -FDG; Ki-67; proliferation; brain tumor
J Nucl Med 2005; 46:945–952

Uncontrolled cellular proliferation is a hallmark of neoplasia. In primary brain gliomas, markers of proliferative potential applied to biopsy samples *ex vivo* have been among the most extensively studied molecular correlates of clinical outcome. Among these markers, the Ki-67 index has been best validated as the histopathologic correlate of clinical outcome (1–5).

Recently, the thymidine analog 3'-deoxy-3'- ^{18}F -fluorothymidine (^{18}F -FLT) has been developed as a PET tracer to image proliferation *in vivo* (6). This tracer is retained in proliferating tissues through the activity of thymidine kinase. ^{18}F -FLT uptake has been shown to reflect the activity of thymidine kinase-1 (TK1), an enzyme expressed during the DNA synthesis phase of the cell cycle (7). TK1 activity is high in proliferating cells and low in quiescent cells. Owing to the phosphorylation of FLT by TK1, negatively charged FLT monophosphate is formed, resulting in intracellular trapping and accumulation of radioactivity (8,9). ^{18}F -FLT as a PET tracer has been investigated in several extracranial tumors, such as human lung cancer, colorectal cancer, melanoma, lymphoma, breast cancer, laryngeal cancer, and soft-tissue sarcomas (10–18). Significant correlations of quantitative ^{18}F -FLT uptake with the immunohistochemistry marker of cell proliferation Ki-67 have been demonstrated in lung cancer, colorectal cancer, and lymphoma.

We designed a prospective study to characterize ^{18}F -FLT uptake in brain gliomas and to investigate whether ^{18}F -FLT PET is more sensitive and specific in detecting gliomas than ^{18}F -FDG PET as well as how well ^{18}F -FLT PET uptake in gliomas *in vivo* correlates with the Ki-67 proliferative marker *ex vivo*. Further, the predictive power of those 2

Received Nov. 1, 2004; revision accepted Feb. 14, 2005.

For correspondence contact: Wei Chen, MD, PhD, Department of Molecular and Medical Pharmacology, Center for Health Sciences, AR-144, David Geffen School of Medicine, UCLA, Los Angeles, CA 90095-6942.

E-mail: weichen@mednet.ucla.edu

tracers for tumor progression and patient survival was evaluated and compared.

MATERIALS AND METHODS

Patients

Twenty-five patients with newly diagnosed or previously treated gliomas (17 men, 8 women; mean age, 47.1 ± 15 y; range, 24–68 y; Table 1) were prospectively studied. The distribution of cases based on the World Health Organization histopathologic

classification was as follows: 7 patients had newly diagnosed glioma (2 grade II, 1 grade III, and 4 grade IV) and 15 were evaluated for recurrence (2 grade II, 3 grade III, and 10 grade IV). Three long-term patients (2 grade III, 1 grade IV) without progression were included as negative control subjects. Long-term patients without progression were defined as (a) no evidence of recurrence based on MRI, (b) not presently undergoing radiation or chemotherapy, and (c) stable clinically and by MRI for >3 y after surgery or last therapy. MRI studies of the brain, including T2-

TABLE 1
Patient Characteristics, Tumoral Tracer Uptake, and Proliferation Fraction (Ki-67 Index)

Patient no.	Age (y)	Sex	Pathology finding	Tumor grade	Pretreatment	FLT		FDG		Surgery after PET	Ki-67 index (%)
						SUV _{max}	T/N ratio	SUV _{max}	T/N ratio		
1	29	F	Glioblastoma	IV	Gamma knife/RT/chemo	0.97	3.64	4.88	0.52	Yes	10
2	65	M	Glioblastoma	IV	Surgery/RT/chemo	1.69	4.88	6.24	1.04	Yes	5
3	63	M	Glioblastoma	IV	Surgery/RT/chemo	1.38	5.12	6.87	2.31	Yes	25
4	56	M	Glioblastoma	IV	Biopsy only	1.23	3.55	2.97	1.02	Yes	10
5	66	M	Glioblastoma	IV	Subtotal resection	2.62	3.93	7.48	2.05	Yes	25
6	52	M	Glioblastoma	IV	Surgery/RT/chemo	2.16	4.68	3.36	1.66	Yes	40
7	65	M	Glioblastoma	IV	Biopsy only	1.15	4.51	7.37	1.40	Yes	40
8	73	M	Glioblastoma	IV	Biopsy/RT	0.88	3.33	2.54	0.80	Yes	2
9	26	M	Anaplastic mixed	III	Biopsy/RT	0.70	3.00	1.75	0.52	Yes	4
10	31	M	Glioblastoma	IV	Biopsy only	3.62	5.81	6.01	2.46	Yes	75
11	40	M	Glioblastoma	IV	Biopsy only	0.40	1.85	4.44	1.03	No	—
12	27	F	Anaplastic mixed	III	Surgery/RT/chemo	0.83	2.70	16.0	2.89	No	—
13	58	F	Glioblastoma	IV	Surgery/RT/chemo	1.02	3.48	5.95	1.45	No	—
14	37	M	Glioblastoma	IV	Surgery/RT/chemo	1.43	3.62	4.90	0.90	No	—
15	60	F	Glioblastoma	IV	Surgery/RT/chemo	1.14	3.28	3.20	0.76	No	—
16	59	M	Glioblastoma	IV	Surgery/RT/chemo	1.07	2.64	7.47	1.18	No	—
17	45	M	Anaplastic oligodendroglioma	III	Surgery/BCNU wafer*	0.95	3.10	3.25	0.94	No	—
18	33	F	Astrocytoma	II	Surgery	0.30	0.77	2.20	0.61	Yes	2
19	59	F	Oligodendroglioma	II	Surgery	0.27	1.02	4.47	0.81	Yes	2
20	31	M	Oligodendroglioma	II	Biopsy only	0.42	1.03	2.77	1.04	Yes	3
21	34	F	Mixed glioma	II	Biopsy only	0.25	1.10	3.20	0.88	No	—
22	51	M	Glioblastoma [†]	IV	Surgery/RT/chemo	0.35	1.07	2.41	0.47	No	—
23	44	M	Anaplastic mixed [†]	III	Surgery/RT/chemo	0.27	1.06	1.36	1.14	No	—
24	65	M	Anaplastic oligodendroglioma [†]	III	Surgery/RT/chemo	0.22	0.93	2.16	0.41	No	—
25	24	F	Anaplastic oligodendroglioma	III	Biopsy only	1.27	1.95	3.43	0.83	Yes	10

*Patient had 1,3-bis-2-chloroethyl-1-nitrosourea (BCNU) wafer implanted at resection site during resective surgery.

[†]Three patients had previously treated gliomas and had been off therapy and stable without clinical or MRI evidence of recurrent disease for >3 y.

SUV_{max} = maximum-pixel standardized uptake value; T/N ratio = ratio of mean uptake of voxels with top 20% SUVs to mean values of contralateral normal brain; RT = radiation therapy; chemo = chemotherapy.

T1-weighted images, before and after the administration of gadolinium-diethylenetriaminepentaacetic acid (Gd-DTPA), were acquired in all patients within 1 wk before the PET scans.

The majority of the patients (14/25) underwent surgical resection of the glioma after the PET study. The mean interval between PET and resection for these patients was 20 d (range, 2–75 d). In the other 11 patients, clinical follow-up and subsequent MR scans (obtained as routine clinical follow-up) were used for evaluating tumor progression based on established criteria (19). Progression was defined if any of the following occurred: (a) an $\geq 25\%$ increase in the sum of products of all measurable lesions over baseline using the same techniques as baseline, (b) a clear worsening of any evaluable disease, (c) an appearance of any new lesion or site, or (d) a failure to return for evaluation due to death or deteriorating condition (unless clearly unrelated to the glioma). The time to tumor progression was the time interval from the date of the PET study to the date of first establishment of disease progression.

All patients gave written consent to participate in this study, which was approved by the UCLA Office for Protection of Research Subjects.

FLT Synthesis

FLT was synthesized by modifying a previously published procedure (20). Briefly, no-carrier-added ^{18}F -fluoride ion was produced by 11-MeV proton bombardment of 95% ^{18}O -enriched water via ^{18}O (p,n) ^{18}F nuclear reaction. This aqueous ^{18}F -fluoride ion ($\sim 18,500$ MBq) was treated with potassium carbonate and Kryptofix 2.2.2. (Aldrich Chemical Co.). Water was evaporated by azeotropic distillation with acetonitrile. The dried K^{18}F /Kryptofix residue thus obtained was reacted with the precursor of FLT (5'-O-[4,4'-dimethoxytrityl]-2,3'-anhydrothymidine) and then hydrolyzed with dilute HCl. The crude ^{18}F -labeled product was purified by semipreparative high-performance liquid chromatography (HPLC) (Phenomenex Aqua column, 25×1 cm; 10% ethanol in water; flow rate, 5.0 mL/min) to give chemically and radiochemically pure ^{18}F -FLT in 555–1,110 MBq (6%–12% radiochemical yield, decay corrected) amounts per batch. The chemical radiochemical purities of the product isolated from the semi-HPLC system were confirmed by an analytic HPLC method (Phenomenex Luna C_{18} column, $25 \text{ cm} \times 4.1 \text{ mm}$; 10% ethanol in water; flow rate, 2.0 mL/min; 287-nm ultraviolet and radioactivity detection; specific activity, ~ 74 Bq/mmol) and found to be $>99\%$. The product was made isotonic with sodium chloride and sterilized by passing through a 0.22- μm Millipore filter into a sterile multidose vial. The final product was sterile and pyrogen free.

PET

^{18}F -FLT and ^{18}F -FDG PET examinations were performed on consecutive days. PET was performed using a high-resolution, full-ring scanner (ECAT EXACT or ECAT HR+; Siemens/CTI), which acquires 47 or 63 contiguous slices simultaneously. No specific dietary instruction was given to the patients except for instructing them to drink plenty of water before and after the PET study (to accelerate ^{18}F -FLT or ^{18}F -FDG excretion).

For ^{18}F -FLT PET, 141–218 MBq of ^{18}F -FLT (mean, 174 MBq; 2.10 MBq/kg) were injected intravenously. A dynamic emission acquisition in 3-dimensional (3D) mode was used (5×1 min, 4×5 min, 2×10 min, 6×5 min frames). This 75-min dynamic protocol was used for the first 11 patients studied. An abbreviated dynamic protocol of 35 min ($7 \text{ frames} \times 5 \text{ min}$) was used for the subsequent 14 patients.

^{18}F -FDG PET was performed based on the standard clinical protocol: 30-min PET after a 60-min uptake period; 148–248 MBq of ^{18}F -FDG (mean, 192 MBq; 2.11 MBq/kg) were injected 1 h before the PET scan. A dynamic scan of 30 min was acquired in 3D mode ($6 \text{ frames} \times 5 \text{ min}$).

At the end of the ^{18}F -FLT and ^{18}F -FDG PET image acquisition, a 5-min transmission scan was acquired in all patients to correct for photon attenuation. PET emission data corrected for photon attenuation, photon scatter, and random coincidences were reconstructed using filtered backprojection and a Hanning filter with a cutoff frequency of 0.5 cycle per bin, yielding a full width at half maximum of 5 mm.

Immunohistochemistry

The tissue-embedded paraffin blocks were recut and serial sections of 3–4 μm were taken for immunohistochemical staining with monoclonal murine antibody MIB-1, an antibody to Ki-67 (1/100 dilution; DAKO Corp.). MIB-1 recognizes the Ki-67 antigen, a 345- and 395-kDa nuclear protein common to proliferating human cells (21).

Serial sections were reviewed by an experienced neuropathologist. An area with high cellularity was chosen for the evaluation of MIB-1 immunostaining of Ki-67. In tissue samples with malignancy, Ki-67 stains were evaluated and designated a score indicating the percentage of positively stained tumor cells per quartile of tumor tissue. All cells with nuclei staining of any intensity were defined as positive. The proliferative activity score, quantified as the percentage of MIB-1-stained nuclei per total nuclei in the sample, was estimated from a representative slide selected by the neuropathologist.

Image Analysis

The region of interest (ROI) of the tumor was defined in the following ways. First, the plane most representative of the tumor was determined by using MRI as the reference by image fusion as well as the determination of the maximum PET tracer uptake. The MRI region was used as a reference and a starting point with location of the tumor area of chief concern specified by the neurooncologist who was evaluating the patients without access to the PET data. This was important, especially in patients who had multiple resections and radiation treatments. The PET image was first fused with the most recent MR scan (MIMVista) obtained within the same week as the PET study (22). Then, specific ROIs were defined by drawing an isocontour on the chosen plane based on 80% of the maximum-pixel standardized uptake value (SUV_{max}). This excluded the central necrosis region of the tumors. Whether this was the plane with the maximum PET uptake in the ROI was further verified by evaluating the SUVs in the ROI through all planes. When there was disagreement, the PET plane with the maximum SUV was chosen. PET data were then summed on 3 consecutive slices with 1 plane above and 1 plane below the maximum plane for quantitative analysis.

To determine the time course of ^{18}F -FLT uptake in tumors and determine the time window of optimal tumor uptake to background ratio, time-activity curves of ^{18}F -FLT uptake were generated in the first 11 patients with 75-min dynamic scans. Uptake in tumor and cerebellum (the latter as the normal brain reference) was evaluated over the 75 min after injection. Time-activity curves were also generated using tumor-to-normal tissue (T/N) ratios. Time curves were averaged for all 11 patients. ^{18}F -FLT uptake in tumors peaked at 5–10 min after injection and remained stable without a significant decline up to 75 min. On the basis of these data, a 35-min

emission acquisition scan beginning at the time of injection was deemed sufficient for image acquisition for the subsequent 14 patients.

^{18}F -FLT data were summed between 5 and 35 min to obtain static images. ^{18}F -FDG data were summed for the 30 min according to the standard clinical protocol. Visual image analysis was performed by 2 experienced nuclear physicians. Activities visibly above background were considered abnormal for ^{18}F -FLT or ^{18}F -FDG uptake. Background was defined as the brain area immediately adjacent to the tumor. For quantitative image analyses, counts in the ROIs were normalized to injected dose per patient's body weight by calculation of SUVs. The SUV_{max} and the mean SUVs in the voxels with the top 20% of the maximal SUV value ($\text{SUV}_{\text{max}20}$) were generated. The T/N ratio was determined by dividing the tumor $\text{SUV}_{\text{max}20}$ with the mean SUV of the contralateral normal tissue.

Statistical Analysis

The Student *t* test was used to compare the uptake values of high-grade versus low-grade gliomas, high-grade gliomas versus stable lesions, and low-grade gliomas versus stable lesions. ^{18}F -FDG and ^{18}F -FLT uptakes were compared using the Wilcoxon nonparametric test. The Ki-67 values and the SUVs for ^{18}F -FLT and ^{18}F -FDG were assessed with linear regression analyses. Sensitivity and specificity were calculated based on the PET data compared with the subsequent pathology and clinical follow-up data. Results were reported with 95% confidence intervals (CIs) when available. The Student *t* test was also used to compare the PET uptake values of those patients who died versus those who were alive. Receiver-operating-characteristic (ROC) curve analysis was used to identify the threshold of the PET uptake value for patients with longer survival. Kaplan–Meier analyses and log rank statistical tests were used to test the power of ^{18}F -FLT and ^{18}F -FDG PET for predicting time to tumor progression as well as patient survival. For the progression-free survival and survival curves, qualitative visual analysis of the PET study data was used (positive vs. negative).

RESULTS

^{18}F -FLT Time–Activity Curves

To analyze the time course of ^{18}F -FLT uptake in the tumor and normal brain as well as define the temporal window for the best tumor-to-normal image contrast, time–activity curves of ^{18}F -FLT uptake of tumor and cerebellum

were generated from the 11 patients with 75-min dynamic scans (Fig. 1A). Tumor showed rapid ^{18}F -FLT uptake, reaching the peak between 5 and 10 min after injection. There was no significant decline through the 75-min scan. Cerebellum ^{18}F -FLT uptake peaked in the first minute after injection and was followed by a sharp decline before reaching a constant low background level. The time course of image contrast (as assessed by tumor-to-contralateral normal tissue ratio), peaked slightly after 5–10 min following injection and remained constant through the 75-min scan (Fig. 1B). On the basis of these results, a 35-min emission acquisition was acquired for the subsequent 14 patients, and ^{18}F -FLT uptake between 5 and 35 min was summed for quantitative uptake analysis.

Visualization of High- and Low-Grade Gliomas with ^{18}F -FLT and ^{18}F -FDG

^{18}F -FLT visualized all 18 high-grade tumors (Fig. 2). Low-grade tumors that did not show contrast enhancement on MRI with Gd-DTPA were not visualized (Fig. 3); neither were all 3 stable lesions in patients in long-term remission. Thus, ^{18}F -FLT was 100% sensitive and specific in all high-grade gliomas in our study population. Five patients with previously treated high-grade gliomas were originally considered stable by MRI and clinical criteria for several months before the PET study. ^{18}F -FLT PET studies were positive but ^{18}F -FDG studies were negative. All 5 patients had tumor progression within 1–3 mo after the PET study (all 5 had tumor progression by subsequent MRI: 1 died in 2 mo, 2 had surgical resection of the recurrent glioma). Thus, ^{18}F -FLT appeared more sensitive (sensitivity, 100%; specificity, 100%) in identifying recurrent high-grade glioma than ^{18}F -FDG PET (sensitivity, 72%; 95% CI, 58%–94%; specificity, 100%).

Comparison of Quantitative ^{18}F -FLT and ^{18}F -FDG Uptake in High- and Low-Grade Gliomas

^{18}F -FLT uptake in normal brain was very low with a mean SUV of 0.34 ± 0.13 (Table 2). The average ^{18}F -FLT SUV_{max} in high-grade (grade III or IV) glioma ($n = 18$) was 1.33 ± 0.75 (Table 2). The average ^{18}F -FLT SUV_{max} values in grade II glioma ($n = 4$; 0.31 ± 0.08) and stable lesions

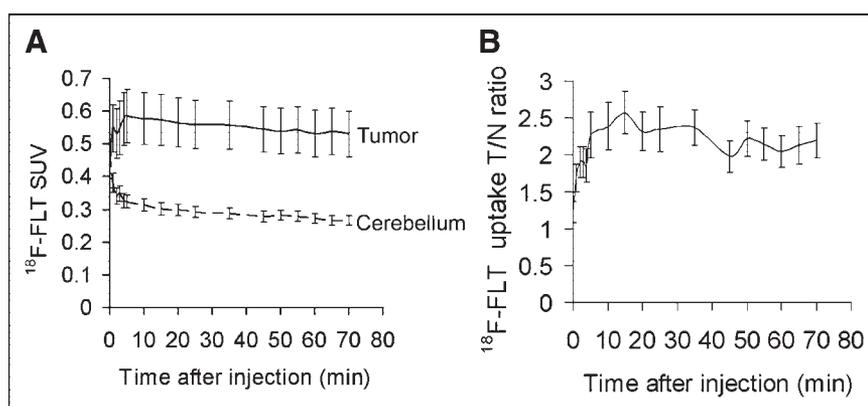

FIGURE 1. Time–activity curves of ^{18}F -FLT uptake summarized for 11 patients over 75 min from time of injection. (A) Time course of ^{18}F -FLT accumulation in tumor tissue (solid line) and cerebellum (dashed line). Tracer uptake is expressed using mean values of voxels with top 20% SUVs. Error bars denote 1 SE from mean uptake. (B) Time course of image contrast (tumor/contralateral normal tissue ratio). Error bars denote 1 SE from mean T/N ratios.

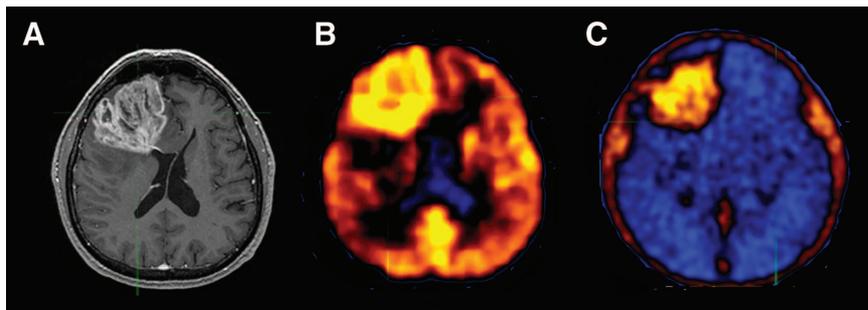

FIGURE 2. Newly diagnosed glioblastoma (patient 7). (A) MRI (contrast-enhanced T1-weighted image) shows large area of contrast enhancement in right frontal lobe. Both ^{18}F -FDG PET (B) and ^{18}F -FLT PET (C) show increased uptake in same area.

(3 patients in long remission; 0.28 ± 0.06) were not significantly higher than the background (T/N ratios, 1.01 ± 0.20 and 1.02 ± 0.08 , respectively). ^{18}F -FDG had much higher absolute SUVs than ^{18}F -FLT, with average SUV_{max} values of 5.45 ± 3.19 , 3.16 ± 0.96 , and 1.97 ± 0.55 for high-grade, low-grade glioma, and stable lesions. However, the T/N ratio was higher with ^{18}F -FLT (T/N ratios, 3.54 ± 1.03 for ^{18}F -FLT and 1.28 ± 0.69 for ^{18}F -FDG) in high-grade glioma ($P = 0.001$). The difference between ^{18}F -FLT and ^{18}F -FDG SUV_{max} in high-grade gliomas was statistically significant ($P = 0.001$; Wilcoxon nonparametric test).

There was a statistically significant difference between ^{18}F -FLT uptake in high- and low-grade gliomas ($P \leq 0.0001$). There was also a statistically significant difference between ^{18}F -FLT uptake in high-grade glioma and stable lesions ($P < 0.0001$). Grade III gliomas showed an intermediate level of ^{18}F -FLT uptake with an average SUV_{max} of 0.91 ± 0.28 ($n = 4$; SUV_{max} range, 0.60–1.27). However, the difference of ^{18}F -FLT uptake between grade III and grade IV glioma was not statistically significant ($P = 0.06$). This may have been due to the relatively small number of grade III gliomas and the relatively wide range of ^{18}F -FLT uptake in these tumors.

There was also a statistically significant difference between ^{18}F -FDG uptake in high- and low-grade gliomas ($P = 0.02$) as well as a statistically significant difference between ^{18}F -FDG uptake in high-grade glioma and stable lesions ($P < 0.001$). As with ^{18}F -FLT studies, the difference of ^{18}F -FDG uptake in grade III and grade IV gliomas in our study was not statistically significant ($P = 0.82$).

Ki-67 Immunohistochemistry

Histopathology was obtained for the 14 patients who underwent surgery after the PET study. In all tumors exam-

ined, linear regression analysis indicated a much more significant correlation of the Ki-67 score with ^{18}F -FLT SUV_{max} ($r = 0.84$; $P < 0.0001$) than with ^{18}F -FDG SUV_{max} ($r = 0.51$; $P = 0.07$) (Fig. 4).

Tumor Uptake of Imaging Probes, Disease Progression, and Patient Survival

At the time of this writing, the clinical follow-up averaged 15.4 mo and ranged from 12 to 20 mo. The time to tumor progression was evaluated on the basis of the clinical MRI criteria in the follow-up studies. Using qualitative visual analysis of positive versus negative PET studies, Kaplan–Meier analysis demonstrated that ^{18}F -FLT predicted the time to tumor progression ($P = 0.0005$; Fig. 5A) better than ^{18}F -FDG PET ($P = 0.03$; Fig. 5B).

Fourteen patients (56%) died (mean time to death, 7.7 ± 4.5 mo) during this investigation. ^{18}F -FLT uptake was twice as high for those patients who died compared with those who survived (1.29 ± 0.66 vs. 0.62 ± 0.36 ; $P = 0.007$). Similarly, ^{18}F -FDG uptake was significantly higher for those patients who died than for the survivors (6.05 ± 3.48 vs. 3.42 ± 1.64 ; $P = 0.03$). ROC analysis demonstrated that 12 mo served as a useful break point for separating those who died versus those who lived with a threshold ^{18}F -FLT SUV_{max} of 0.82 (sensitivity, 80%; specificity, 77.8%). A similar ROC analysis for ^{18}F -FDG demonstrated a threshold SUV_{max} of 3.36 (sensitivity, 60%; specificity, 55.6%). Kaplan–Meier survival analysis demonstrated a more significant prognostic power of ^{18}F -FLT PET ($P = 0.005$) than ^{18}F -FDG PET ($P = 0.08$) in predicting significantly longer survival in patients with SUV_{max} below the thresholds than those above the thresholds.

The prognostic power of the 2 tracers in predicting patient survival can also be demonstrated using qualitative

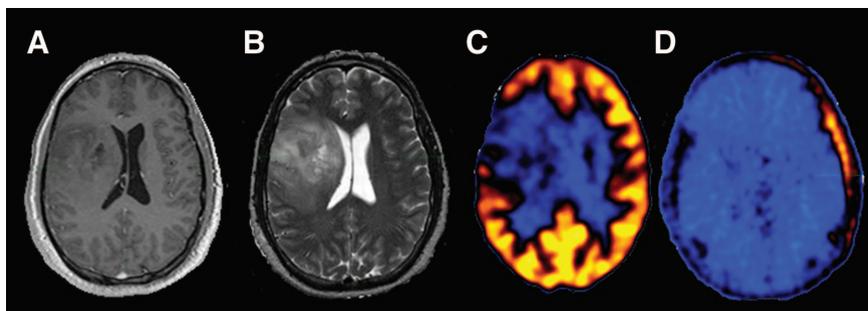

FIGURE 3. Newly diagnosed grade II oligodendroglioma (patient 20). (A) T1-weighted MR image. (B) T2-weighted MR image. (C) ^{18}F -FDG PET. (D) ^{18}F -FLT PET.

TABLE 2
 ^{18}F -FLT and ^{18}F -FDG Uptake Comparisons

Tumor grade	^{18}F -FLT SUV_{max}	^{18}F -FLT T/N ratio	^{18}F -FDG SUV_{max}	^{18}F -FDG T/N ratio
High	1.33 ± 0.75	3.54 ± 1.03	5.45 ± 3.19	1.28 ± 0.69
Low	0.31 ± 0.08	1.01 ± 0.20	3.16 ± 0.96	0.84 ± 0.18
Stable lesion	0.28 ± 0.06	1.02 ± 0.08	1.97 ± 0.55	0.67 ± 0.41
Normal brain*	$0.34 \pm 0.13^*$	1.00 ± 0.13	$4.0 \pm 1.68^*$	1.00 ± 1.68

*Defined using equal number of voxels in contralateral normal tissue that mirrored tumor voxels with top 20% SUVs ($\text{SUV}_{\text{max}20}$). Data are expressed as mean \pm SD.

visual analysis of the PET data (positive vs. negative). Kaplan–Meier survival curves demonstrated a more significant power of ^{18}F -FLT PET for patient survival ($P = 0.001$; Fig. 5C). ^{18}F -FDG PET showed less power for predicting survival ($P = 0.06$; Fig. 5D).

DISCUSSION

To our knowledge, this is the first clinical study to systematically compare ^{18}F -FLT PET with ^{18}F -FDG PET in human gliomas in relation to sensitivity in evaluating recurrent high-grade glioma, Ki-67 proliferation indices, time to tumor progression, and patient survival. In this study, we demonstrated that glioma uptake of ^{18}F -FLT was relatively rapid, peaking within 5–10 min. This peak activity was maintained for >1 h. Gliomas can be imaged with high-contrast ^{18}F -FLT PET over 35 min without a delay between injection and imaging. Published studies of ^{18}F -FLT PET in imaging extracranial tumors typically used similar uptake times as for ^{18}F -FDG, starting at 60 min after injection. Our result is in accordance with reports by Pio et al. (23,24) and observations by Visvikis et al. (25) from dynamic ^{18}F -FLT PET studies of breast cancer and colorectal cancers showing rapid tracer accumulation in the first 5–10 min followed by stable tracer retention. Thus, imaging can commence shortly after tracer injection and 35 min of imaging is sufficient to obtain excellent image quality.

^{18}F -FDG PET has enjoyed wide popularity for imaging extracranial tumors. It has also been used extensively in brain tumor imaging (26). However, several studies have

demonstrated diagnostic limitations of ^{18}F -FDG PET for imaging brain tumors (26–28). ^{18}F -FDG has shown particular difficulty in characterizing tumors in the brain due to the high basal glucose metabolic rate of normal brain tissue. ^{18}F -FDG uptake of low-grade tumors is generally similar to that of normal white matter, and high-grade tumor uptake can be similar to that of normal gray matter, thus decreasing the sensitivity of lesion detection. We demonstrated that ^{18}F -FLT PET uptake in gliomas had a lower SUV than ^{18}F -FDG. However, the T/N ratio was higher than for ^{18}F -FDG, resulting in higher image contrast, due to the low normal brain tissue uptake of ^{18}F -FLT. This result is consistent with previously reported results (29–31) and is in contrast with ^{18}F -FLT PET studies in extracranial tumors, where PET with ^{18}F -FLT generally shows poorer lesion detection than with ^{18}F -FDG. There was no detectable ^{18}F -FLT in tumors that did not show contrast enhancement in MRI, consistent with the notion that ^{18}F -FLT does not appear to readily cross the blood–brain barrier (29,30,32).

In this study we found that ^{18}F -FLT was more sensitive than ^{18}F -FDG for evaluating recurrent high-grade gliomas. It was shown previously that recurrent tumor ^{18}F -FDG uptake could be lower than that of the normal white matter, and necrosis could have ^{18}F -FDG uptake higher than that of the normal white matter (27,33). Thus, ^{18}F -FLT PET has the advantage in detecting tumor recurrence since there is little uptake in normal brain. The sensitivity for detecting recurrent tumor in our studies with ^{18}F -FDG was lower than that in some previously reported studies (33–35); this finding is

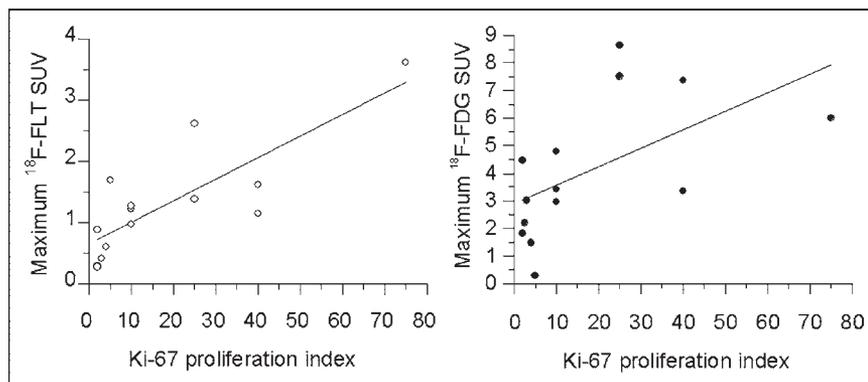

FIGURE 4. Linear regression analysis of maximum tumoral SUVs of ^{18}F -FLT and ^{18}F -FDG and Ki-67 proliferation index. Maximum ^{18}F -FLT SUV is significant for $P < 0.0001$ ($r = 0.84$). Maximum ^{18}F -FDG SUV is significant for $P = 0.07$ ($r = 0.51$).

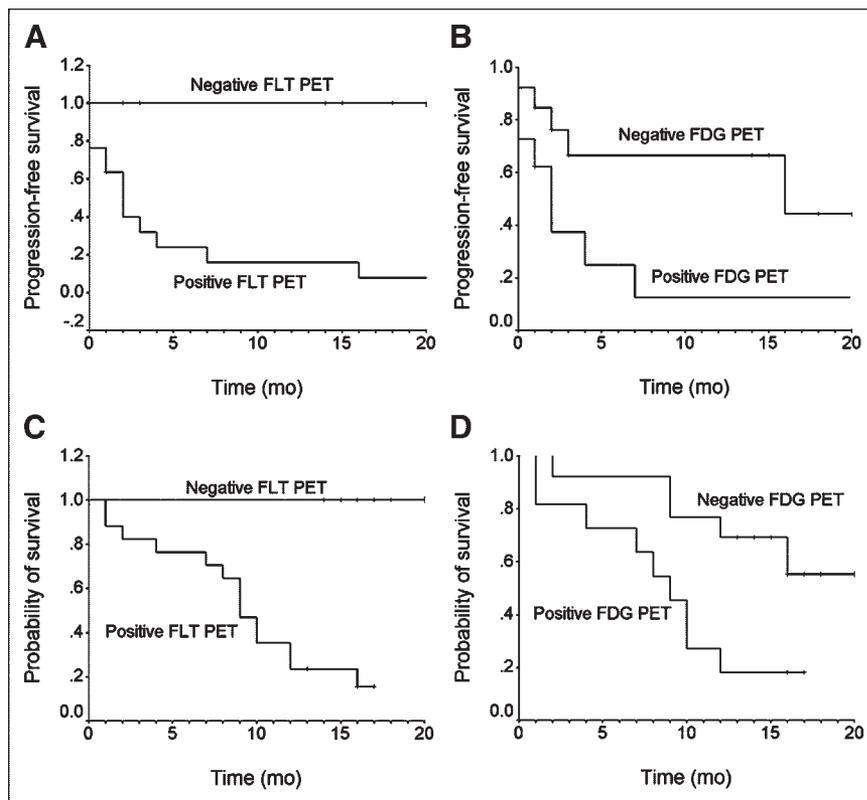

FIGURE 5. (A and B) Kaplan–Meier curves for progression-free survival for 25 patients comparing ^{18}F -FLT and ^{18}F -FDG PET results. (A) Predictive power of ^{18}F -FLT for time to tumor progression ($P = 0.0005$). (B) Predictive power of ^{18}F -FDG for time to tumor progression ($P = 0.03$). (C and D) Kaplan–Meier curves for survival for 25 patients comparing ^{18}F -FLT and ^{18}F -FDG PET results. (C) Predictive power of ^{18}F -FLT PET for survival is significant for $P = 0.001$. (D) Predictive power of ^{18}F -FDG PET for survival is significant for $P = 0.06$.

likely due to the fact that one third of our study patients were considered “stable” clinically and radiographically for several months before the study. It is this patient population that frequently presents a diagnostic challenge. We found that 5 of these patients with negative ^{18}F -FDG PET but positive ^{18}F -FLT PET had tumor progression within 1–3 mo after the PET study. ^{18}F -FLT PET may help to define tumor activity by imaging tumors with greater sensitivity than ^{18}F -FDG PET. Consistently, as demonstrated by Kaplan–Meier analysis, ^{18}F -FLT PET was a better predictor of tumor progression than ^{18}F -FDG PET.

In this study, there was a close correlation between ^{18}F -FLT SUV_{max} and Ki-67 ($r = 0.84$; $P < 0.0001$). Therefore, ^{18}F -FLT could serve as a surrogate marker for proliferative activity in human gliomas—thus, adding to the rapidly growing list of human tumors examined with ^{18}F -FLT PET in which a good correlation between ^{18}F -FLT uptake and Ki-67 has been demonstrated. The ^{18}F -FDG correlation with Ki-67 was relatively low ($r = 0.51$), in agreement with other studies ($r = 0.41$ – 0.73) (36,37).

A significant relationship between ^{18}F -FLT uptake and survival was found in this study. Since proliferation has been demonstrated as the most important surrogate maker for survival of patients with gliomas (1–5), this finding provides further—though indirect—support for ^{18}F -FLT as a marker of proliferation in vivo.

As a key limitation of the present study, it should be noted that only 3 patients with stable lesions in long-term remission as negative control subjects were available, be-

cause of the fact that most patients with high-grade gliomas generally have a fulminant clinical course and a cure is a relatively rare event. We also did not find a case of pure radiation necrosis, as the majority of our patients had high-grade gliomas and pure radiation necrosis is a relatively rare event in this patient group (38). Thus, our study provided very limited data on the specificity of ^{18}F -FLT PET and on the use of ^{18}F -FLT PET in the differential diagnosis of active tumor versus radiation necrosis. In addition, our study included only patients with a documented history of gliomas; thus, the specificity of ^{18}F -FLT PET for patients with unknown brain lesions was not investigated. Finally, this study did not address the mechanism of ^{18}F -FLT uptake. As ^{18}F -FLT is only retained in brain tumors where there is breakdown of the blood–brain barrier, one potential concern is that ^{18}F -FLT may be largely tracking the breakdown of the barrier. The excellent correlation of the ^{18}F -FLT SUVs and the proliferation index, as well as the sustained uptake up to 75 min after injection, argues against this being the only process driving ^{18}F -FLT uptake. Further study is needed to address this issue.

CONCLUSION

Prognostically useful ^{18}F -FLT PET emission scans can be acquired beginning 5 min after injection over a 30-min period. In contrast with our experience and that of others in the study of extracranial tumors, the detection rate of gliomas was high, likely due to the very low background uptake

in normal brain tissue. ^{18}F -FLT PET was more sensitive in evaluating recurrent high-grade gliomas than ^{18}F -FDG. ^{18}F -FLT uptake correlated significantly better with the Ki-67 proliferation index than did ^{18}F -FDG in brain gliomas. ^{18}F -FLT PET also had better prognostic power than ^{18}F -FDG to predict the time to tumor progression, as well as survival, and, therefore, may be particularly useful for assessment of therapy response (23,24,39–40). The study provided limited data on the specificity of ^{18}F -FLT PET for nonneoplastic lesions.

ACKNOWLEDGMENTS

This study was supported by grant P50 CA 086306 from the National Cancer Institute. The authors thank Amber Luke for administrative support, Michael Quinn for MRI database support, the UCLA Cyclotron staff for PET tracer production, and the UCLA Ahmanson Biological Imaging Center technologists Larry Pang, Jean-Richard Eugene, and Molly Lampignano for their technical support in PET acquisition.

REFERENCES

- Gryzbicki DM, Moore SA. Implications of prognostic markers in brain tumors. *Clin Lab Med*. 1999;19:833–847.
- Reavey-Cantwell JF, Haroun RI, Zahurak M, et al. The prognostic value of tumor markers in patients with glioblastoma multiforme: analysis of 32 patients and review of the literature. *J Neurooncol*. 2001;55:195–204.
- Montine TJ, Vandersteenhoven JJ, Aguzzi A, et al. Prognostic significance of Ki-67 proliferation index in supratentorial fibrillary astrocytic neoplasms. *Neurosurgery*. 1994;34:674–678.
- Sallinen PK, Haapasalo HK, Visakorpi T, et al. Prognostication of astrocytoma patient survival by Ki-67 (MIB-1), PCNA, and S-phase fraction using archival paraffin-embedded samples. *J Pathol*. 1994;174:275–282.
- Wakimoto H, Aoyagi M, Nakayama T, et al. Prognostic significance of Ki-67 labeling indices obtained using MIB-1 monoclonal antibody in patients with supratentorial astrocytomas. *Cancer*. 1996;77:373–380.
- Shields A, Grierson J, Dohmen B, et al. Imaging proliferation in vivo with F-18 FLT and positron emission tomography. *Nat Med*. 1998;4:1334–1336.
- Rasey JS, Grierson JR, Wiens LW, et al. Validation of FLT uptake as a measure of thymidine kinase-1 activity in A549 carcinoma cells. *J Nucl Med*. 2002;43:1210–1217.
- Toyohara J, Waki A, Takamatsu S, et al. Basis of FLT as a cell proliferation marker: comparative uptake studies with ^3H thymidine and ^3H arabinothymidine, and cell-analysis in 22 asynchronously growing tumor cell lines. *Nucl Med Biol*. 2002;29:281–287.
- Schwartz JL, Grierson JR, Rasey JS, et al. Rates of accumulation and retention of 3'-deoxy-3'-fluorothymidine (FLT) in different cell lines. *J Nucl Med*. 2001;42:283–290.
- Buck AK, Halter G, Schirrmester H, et al. Imaging proliferation in lung tumors with PET: ^{18}F -FLT versus ^{18}F -FDG. *J Nucl Med*. 2003;44:1426–1431.
- Buck AK, Schirrmester H, Hetzel M, et al. 3-Deoxy-3- ^{18}F fluorothymidine-positron emission tomography for noninvasive assessment of proliferation in pulmonary nodules. *Cancer Res*. 2002;62:3331–3334.
- Vesselle H, Grierson J, Muzi M, et al. In vivo validation of 3'-deoxy-3'- ^{18}F fluorothymidine (^{18}F FLT) as a proliferation imaging tracer in humans: correlation of ^{18}F FLT uptake by positron emission tomography with Ki-67 immunohistochemistry and flow cytometry in human lung tumors. *Clin Cancer Res*. 2002;8:3315–3323.
- Francis DL, Freeman A, Visvikis D, et al. In vivo imaging of cellular proliferation in colorectal cancer using positron emission tomography. *Gut*. 2003;52:1602–1606.
- Wagner M, Seitz U, Buck A, et al. 3'- ^{18}F Fluoro-3'-deoxythymidine (^{18}F -FLT) as positron emission tomography tracer for imaging proliferation in a murine B-cell lymphoma model and in the human disease. *Cancer Res*. 2003;63:2681–2687.
- Cobben DC, Jager PL, Elsinga PH, et al. 3'- ^{18}F -Fluoro-3'-deoxy-L-thymidine: a new tracer for staging metastatic melanoma? *J Nucl Med*. 2003;44:1927–1932.
- Francis DL, Visvikis D, Costa DC, et al. Potential impact of [^{18}F]3'-deoxy-3'-fluorothymidine versus [^{18}F]fluoro-2-deoxy-D-glucose in positron emission tomography for colorectal cancer. *Eur J Nucl Med Mol Imaging*. 2003;30:988–994.
- Cobben DC, Van der Laan BF, Maas B, et al. ^{18}F -FLT PET for visualization of laryngeal cancer: comparison with ^{18}F -FDG PET. *J Nucl Med*. 2004;45:226–231.
- Cobben DC, Elsinga PH, Suurmeijer AJ, et al. Detection and grading of soft tissue sarcomas of the extremities with ^{18}F -3'-fluoro-3'-deoxy-L-thymidine. *Clin Cancer Res*. 2004;10:1685–1690.
- Macdonald DR, Cascino TL, Schold SC Jr, et al. Response criteria for phase II studies of supratentorial malignant glioma. *J Clin Oncol*. 1990;8:1277–1280.
- Blocher A, Kuntzsch M, Wei R, et al. Synthesis and labeling of 5'-O-(4,4'-dimethoxytrityl)-2,3'-anhydrothymidine for [^{18}F]FLT preparation. *J Radioanal Nucl Chem*. 2002;251:55–58.
- Key G, Becker MH, Baron B, et al. New Ki-67-equivalent murine monoclonal antibodies (MIB 1-3) generated against bacterially expressed parts of the Ki-67 cDNA containing three 62 base pair repetitive elements encoding for the Ki-67 epitope. *Lab Invest*. 1993;68:629–636.
- Wong TZ, Turkington TG, Hawk TC, Coleman RE. PET and brain tumor image fusion. *Cancer J*. 2004;10:234–242.
- Pio BS, Park CK, Satyamurthy N, Czernin J, Phelps ME, Silverman DH. PET with fluoro-L-thymidine allows early prediction of breast cancer response to chemotherapy [abstract]. *J Nucl Med*. 2003;44(suppl):246P.
- Pio BS, Park CK, Pietras RJ, et al. Five minutes of imaging with [^{18}F]fluoro-L-thymidine (FLT) predicts long-term post-therapy response in breast cancer patients [abstract]. *J Nucl Med*. 2004;45(suppl):241P.
- Visvikis D, Francis D, Mulligan R, et al. Comparison of methodologies for the in vivo assessment of ^{18}F FLT utilisation in colorectal cancer. *Eur J Nucl Med Mol Imaging*. 2004;31:169–178.
- Wong TZ, van der Westhuizen GJ, Coleman RE. Positron emission tomography imaging of brain tumors. *Neuroimaging Clin N Am*. 2002;12:615–626.
- Ricci PE, Karis JP, Heiserman JE, et al. Differentiating recurrent tumor from radiation necrosis: time for re-evaluation of positron emission tomography? *AJNR*. 1998;19:407–413.
- Olivero WC, Dulebohn SC, Lister JR. The use of PET in evaluating patients with primary brain tumors: is it useful? *J Neurol Neurosurg Psychiatry*. 1995;58:250–252.
- Dohman BM, Shields AF, Grierson JR, et al. [^{18}F] FLT-PET in brain tumors [abstract]. *J Nucl Med*. 2000;41(suppl):966P.
- Bendaly EA, Sloan AE, Dohmen BM, et al. Use of ^{18}F -FLT-PET to assess the metabolic activity of primary and metastatic brain tumors [abstract]. *J Nucl Med*. 2002;42(suppl):401P.
- Jacobs AH, Dittmar C, Garlip G, et al. Identification of DNA and amino acid metabolism in human gliomas by PET [abstract]. *J Cereb Blood Flow Metab*. 2003;1(suppl):376P.
- Spence AM, Muzi M, Grierson JR, et al. Initial assessment of [^{18}F] 3'-deoxy-3'-fluorothymidine (FLT) for PET imaging of DNA biosynthesis in glioma patients [abstract]. *J Nucl Med*. 2004;45(suppl):512P.
- Doyle WK, Budinger TF, Valk PE, Levin VA, Gutin PH. Differentiation of cerebral radiation necrosis from tumor recurrence by [^{18}F] FDG and ^{87}Rb positron emission tomography. *J Comput Assist Tomogr*. 1987;11:563–570.
- Patronas NJ, Di Chiro G, Brooks RA, et al. Work in progress: [^{18}F] fluorodeoxyglucose and positron emission tomography in the evaluation of radiation necrosis of the brain. *Radiology*. 1982;144:885–889.
- Di Chiro G, Oldfield E, Wright DC, et al. Cerebral necrosis after radiotherapy and/or intraarterial chemotherapy for brain tumors: PET and neuropathologic studies. *AJR*. 1988;150:189–197.
- Avril N, Menzel MJ, Dose J, et al. Glucose metabolism of breast cancer assessed by ^{18}F -FDG PET: histologic and immunohistochemical tissue analysis. *J Nucl Med*. 2001;42:9–16.
- Vesselle H, Schmidt RA, Pugsley JM, et al. Lung cancer proliferation correlates with [^{18}F] fluorodeoxyglucose uptake by positron emission tomography. *Clin Cancer Res*. 2000;6:3837–3844.
- Herholz K, Heiss WD. Positron emission tomography in clinical neurology. *Mol Imaging Biol*. 2004;6:239–269.
- Dittmann H, Dohmen BM, Kehlbach R, et al. Early changes in [^{18}F] FLT uptake after chemotherapy: an experimental study. *Eur J Nucl Med Mol Imaging*. 2002;11:1462–1469.
- Shields A, Mankoff D, Link J, et al. Carbon-11-thymidine and FDG to measure therapy response. *J Nucl Med*. 1998;39:1757–1762.



The Journal of
NUCLEAR MEDICINE

Imaging Proliferation in Brain Tumors with ^{18}F -FLT PET: Comparison with ^{18}F -FDG

Wei Chen, Timothy Cloughesy, Nirav Kamdar, Nagichettiar Satyamurthy, Marvin Bergsneider, Linda Liao, Paul Mischel, Johannes Czernin, Michael E. Phelps and Daniel H.S. Silverman

J Nucl Med. 2005;46:945-952.

This article and updated information are available at:
<http://jnm.snmjournals.org/content/46/6/945>

Information about reproducing figures, tables, or other portions of this article can be found online at:
<http://jnm.snmjournals.org/site/misc/permission.xhtml>

Information about subscriptions to JNM can be found at:
<http://jnm.snmjournals.org/site/subscriptions/online.xhtml>

The Journal of Nuclear Medicine is published monthly.
SNMMI | Society of Nuclear Medicine and Molecular Imaging
1850 Samuel Morse Drive, Reston, VA 20190.
(Print ISSN: 0161-5505, Online ISSN: 2159-662X)

© Copyright 2005 SNMMI; all rights reserved.